

## Perinatal stroke syndromes: Similarities and diversities in aetiology, outcome and management

Joel Fluss, Mickaël Dinomais, Stéphane Chabrier

### ▶ To cite this version:

Joel Fluss, Mickaël Dinomais, Stéphane Chabrier. Perinatal stroke syndromes: Similarities and diversities in aetiology, outcome and management. European Journal of Paediatric Neurology, 2019, 23 (3), pp.368-383. 10.1016/j.ejpn.2019.02.013 . hal-02535039

## HAL Id: hal-02535039 https://univ-angers.hal.science/hal-02535039

Submitted on 25 Oct 2021

**HAL** is a multi-disciplinary open access archive for the deposit and dissemination of scientific research documents, whether they are published or not. The documents may come from teaching and research institutions in France or abroad, or from public or private research centers. L'archive ouverte pluridisciplinaire **HAL**, est destinée au dépôt et à la diffusion de documents scientifiques de niveau recherche, publiés ou non, émanant des établissements d'enseignement et de recherche français ou étrangers, des laboratoires publics ou privés.



Distributed under a Creative Commons Attribution - NonCommercial 4.0 International License

1	
2	
3	
4	Perinatal stroke syndromes: similarities and diversities in aetiology, outcome and
5	management
6	
7	Joel Fluss <sup>1</sup> MD, Mickaël Dinomais <sup>2,3</sup> MD-PhD, Stéphane Chabrier <sup>4,5</sup> MD
8	
9	
10	
11	
12	
13	1. Geneva University Hospital, Paediatric Neurology Unit, Geneva, Switzerland
14	2. Univ Angers, Laboratoire d'Ingénierie des Systèmes Automatisés (LISA), F-49000 Angers, France
15	3. LUNAM, CHU Angers, Physical and Rehabilitation Medicine Department, F-49000 Angers, France
16	4. CHU Saint-Étienne, French Centre for Paediatric Stroke, Paediatric Physical and Rehabilitation Medicine
17	Department, INSERM, CIC 1408, F-42055 Saint-Étienne, France
18	5. INSERM, U1059 Sainbiose, Univ Saint-Étienne, Univ Lyon, F-42023 Saint-Étienne, France.
19	
20	Correspondence: stephane.chabrier@chu-st-etienne.fr; Tel: (33)477120786; Fax (33)477127613.
21	Keys words: paediatric stroke, development, brain recovery, plasticity.
22	Word count: 5812; Table: 1; Figures: 6; References: 123.
23	Cover title: Perinatal stroke: causes and outcomes.
24	All authors have read and approved the submitted manuscript. The manuscript has not been
25	submitted elsewhere nor published elsewhere in whole or in part.

27

With a birth-prevalence of 37-67/100,000 (mostly term-born), perinatal stroke
encompasses distinct disease-states with diverse causality, mechanism, time of onset, mode
of presentation and outcome.

Neonatal primary haemorrhagic stroke and ischemic events (also divided into neonatal arterial ischemic stroke and neonatal cerebral sinus venous thrombosis) that manifest soon after birth are distinguished from presumed perinatal – ischemic or haemorrhagic – stroke. Signs of the latter become apparent only beyond the neonatal period, most often with motor asymmetry or milestones delay, and occasionally with seizures. Acute or remote MRI defines the type of stroke and is useful for prognosis.

Acute care relies on homeostatic maintenance. Seizures are often self-limited and anticonvulsant agents might be discontinued before discharge. Prolonged anticoagulation for a few weeks is an option in some cases of sinovenous thrombosis. Although the risk of severe impairment is low, many children develop mild to moderate multimodal developmental issues that require a multidisciplinary approach.

#### 43 I. Introduction

While being suspected for more than a century, the diversity of perinatal cerebrovascular disorders has long been ignored.[1] Neuroimaging has revolutionised this field and underlying pathophysiological mechanisms are starting to be elucidated, leaving open the prospect of preventive, neuroprotective and therapeutic strategies.

As in later periods in life, perinatal stroke is dichotomized in ischemia and haemorrhage. 48 The generic term *perinatal ischemic stroke* encompasses "heterogeneous conditions with a 49 brain injury due focal cerebral arterial or venous occlusion, occurring between 20 weeks 50 of foetal life through 28th postnatal day".[2] This definition and its main subcategories, 51 have been complemented by a more mechanistic classification, relying on imaging 52 findings. They enable the recognition of diverse categories of cerebrovascular 53 complications that can be identified in the setting of acute manifestations in term newborns 54 (or either incidentally) or later in infancy in case of delayed presentation.[3,4] Ischemic 55 stroke can also occur in preterm newborns, in whom it presents with some distinct 56 57 features.[5]

The delineation of perinatal haemorrhagic stroke (PHS) is more challenging, due to 58 numerous conditions in the perinatal period that present with intracranial bleeding, 59 particularly in the preterm.[6] Perinatal haemorrhagic stroke is thus generally restricted to 60 term and near-term newborns, who manifest "with encephalopathy, seizures, altered 61 mental status, and/or neurological deficit within the first 28 days of life with a focal 62 collection of blood within the brain parenchyma confirmed by neuroimaging or 63 autopsy".[7] By analogy with its ischemic counterpart, is divided into neonatal 64 haemorrhagic stroke (NHS) that manifests early, haemorrhagic transformation of a 65 primary (arterial, venous or hypoxic) ischemic injury and presumed PHS in case of delayed 66 presentation.[7] 67

In sum, six main perinatal stroke syndromes can be delineated, that differ regarding the 68 timing of the insult and of the clinical presentation, whether it is primary haemorrhagic or 69 ischemic, and in the latter, whether it is related to an arterial or a venous occlusion (Fig. 1 70 71 and Table). Two population-based studies have estimated the birth-prevalence of the whole spectrum of perinatal stroke between 37 and 67/100,000.[8] The aim of the present paper is 72 to emphasize recent advances that have allow a better understanding of the 73 pathophysiology, management and outcome of the various form of perinatal stroke 74 75 conditions. This review will not cover foetal ischemic and haemorrhagic stroke identified on prenatal imaging.[9] 76

77

#### 78 II. Neonatal arterial ischemic stroke (NAIS)

NAIS has been the most studied and will serve as a paradigm for other entities, notably
concerning outcome. Although now well recognised, its complex pathogenesis has not
been solved, hindering the implementation of preventive actions.

82

#### 83 II.a Epidemiology

According to the five available population-based studies specifically dedicated to NAIS, its 84 birth-prevalence in term and near-term newborns varies from 6 to 17/100,000.[10] In the 85 Swiss Paediatric Stroke Registry that collects longitudinally all paediatric ischemic strokes 86 since 2000, the observed figure for NAIS is 13/100,000 (95% confidence interval 11-87 16/100,000) or 1/8000 live births.[11] It must here highlighted that most studies on NAIS 88 have excluded preterm newborns, in whom AIS is most often found incidentally by routine 89 cranial ultrasound (CUS) screening in the absence of overt clinical manifestations. One 90 91 single-centre study has estimated the birth-prevalence of perinatal AIS to be around 7/1000 in newborns with a gestational age (GA) of less than 34 weeks.[12,13] 92

NAIS cannot be reduced to a single determinant and numerous maternal, foetal and 93 94 neonatal characteristics have been emphasized. Beyond this apparent diversity, casecontrol studies dedicated to NAIS (n=7; 353 patients) have identified with high consistency 95 96 four sets of risk factors: (1) male sex, (2) obstetrical determinants (first pregnancy, caesarean section), and two perinatal complications: (3) perpartum hypoxia, and (4) 97 foetal/neonatal inflammatory state.[14] Perinatal asphyxia concomitant to NAIS, reflected 98 by perpartum markers, is demonstrated in all case-control studies as well as in one meta-99 100 analysis.[15] Current evidence suggests that although both conditions share similar determinants, hypoxic-ischemic encephalopathy (HIE) per se is rarely associated with true 101 102 infarction.[16] Most studies emphasize the role of materno-foetal infection/inflammation that might be responsible for placental inflammatory and thrombotic modifications.[14,17] 103 104 Much interest was focused initially on inherited or acquired prothrombotic states but their 105 contribution to perinatal stroke is probably minor.[18] Furthermore, it does not seem to 106 change the acute and long-term management or the outcome, notably the risk of 107 recurrence.[19] As a consequence, a systematic screening of biological prothrombotic 108 factors is no longer recommended in NAIS, except in specific circumstances such as multiple thrombosis, a thrombotic family history, or recurrent miscarriages suggestive of 109 antiphospholipid syndrome.[20] 110

In summary, most studies seeking to identify risk factors associated with NAIS are converging to a multifactorial origin. Furthermore, the risk is dramatically increased when these factors (essentially perpartum events) are cumulative.[16] The onset of stroke in this narrow time-window might be increased by the physiological hypercoagulable state of the peripartum period. The implication of instrumental delivery and birth trauma has been a matter of medico-legal debates. Due to the high number of assisted deliveries and the rare occurrence of NAIS, it is assumed that forceps or vacuum's use is not causative. Yet one

cannot rule out that under specific circumstances such as macrosomia and shoulder
dystocia, traumatic cervical arterial injury can lead to stroke. These cases are however
exceptional and should be carefully investigated.[21,22]

In addition, specific neonatal conditions such as bacterial meningitis and congenital heart disease or invasive care after birth (central catheter, cardiac surgery/procedure, extracorporeal membrane oxygenation) may predispose to NAIS. Hypoglycemia might predispose to posterior artery stroke.[23] Primary cerebral neonatal arteriopathy is exceptional and might be part of a diffuse genetic disorder.[24] In preterm AIS, twin-totwin transfusion syndrome, fetal heart rate abnormality and hypoglycemia are independent risk factors.[12]

128

#### 129 II.b Pathogenesis

130 It is presumed that the main materno-foetal interface, namely the placenta, plays a key role, being furthermore the most plausible embolic source.[22,25] Due to foetal circulation 131 132 characteristics, a clot migrating from the umbilical vein will indeed preferentially embolize to the left cerebral hemisphere through the foramen ovale, which is actually the main site of 133 infarction observed *in vivo*. In addition, an elegant study has shown that multiple thrombi can be 134 found on this direct route from placenta to brain and even in other systemic organs, thus 135 136 endorsing the placenta-embolic hypothesis.[26] Some cases with carotid or middle cerebral 137 artery (MCA) occlusion have been reported, but cerebral vessels are usually patent at the time of first imaging leading one to suspect that vessel recanalization has already occurred.[22] 138 When available, a placental disorder is found in 80% of cases in the form of foetal 139 placental thrombotic vasculopathy or chorioamnionitis with foetal endovasculitis.[17,27] 140 141 Chorioamnionitis might lead to the release of cytokines, thus promoting diffuse foetal arteriopathy, thrombus formation and eventually in preclinical models, intracranial 142

arteritis.[14,28] Other potential embolic (e.g. cardiac) sources might exist.[29] When a
traumatic birth injury is presumed, cervical artery dissection is theoretically plausible but has
rarely been proven.[30] A carotid artery occlusion might be a warning sign.[22]

146 The high propensity for seizures as leading manifestations of neonatal stroke rather than a

147 neurological deficit is explained by specific characteristics and properties of the immature brain,

including excitatory GABAergic neurons and bilateral corticospinal tracts projections.[31]

149

#### 150 III.c Clinical manifestations

The prototypic scenario is characterised by: 1) unilateral repetitive clonic seizures, at Day 1-3; 2) in a term baby who is otherwise well; and 3) whose imaging reveals an infarction with preferential involvement of the superficial left MCA territory. Seizures occurring <12 h after birth are uncommon in NAIS and point to HIE. Mixed patterns are however possible.[32]

Seizures can be the sole symptom in half of newborns.[11,21] Altered level of consciousness, tone abnormality, focal neurological deficits, unexplained apnoea and respiratory or feeding difficulties are found in less than one third.[33] Persisting encephalopathy, namely significant depressed level of alertness, tone, reflexes and respiratory drive, is unusual in NAIS and should lead to consider differential diagnoses. In the preterm, acute clinical manifestations are unusual and the diagnosis is often made incidentally upon systematic cerebral imaging screening.[5,12]

163

#### 164 II.d Imaging

165 CUS, a reliable bedside imaging tool in the neonatal intensive care unit, is often performed
166 at first line. In cortical ischemic stroke, it may detect an area of triangular cortical-based
167 hyperechogenicity within an arterial territory and coupled Doppler examination can
7

eventually detect a luxury perfusion. A recent Spanish study reports that CUS sensitivity to 168 detect an acute NAIS might be higher than previously reported, if performed in 169 experienced hands.[34] A similar conclusion was reached in the setting of perforator 170 ischemic strokes that are captured by serial CUS screening in ill-newborns, notably 171 preterm.[35] Nevertheless the main limit of CUS remains its low sensitivity in non-172 experience hands, for small lesions and stroke outside of the MCA territory.[36,37] In 173 addition, crucial data regarding the precise localisation and extent of the infarct might not 174 175 be identified.[25,38] Computed tomography (CT) is not recommended due to radiation and low sensitivity in the acute phase.[20] 176

Magnetic Resonance Imaging (MRI) is thus the modality of choice in order to confirm the 177 diagnosis and to provide additional prognostic information.[37,39] The parenchymal 178 examination should be supplemented by MR angiography (MRA) of the cerebral and the 179 180 neck arteries. Diffusion Weight Imaging (DWI) is the most useful sequence at onset showing restricted diffusion within a few hours: high B1000 signal and low restriction 181 182 coefficient values that persist for 6 to 10 days.[40] High signal on T2-sequences with loss 183 of grey-white matter differentiation and low signal on T1-sequences become obvious after a few days. This pattern will rapidly evolve to loss of tissue leading to cystic change 184 visualized from Day 14. 185

The size and location of the infarct are better circumscribed if the MRI is postponed or repeated after a few days, and have important prognostic values. Most newborns show an acute infarct within the MCA territory, but different patterns of involvement are associated with diverse outcome.[41] Concomitant involvement of the cerebral cortex, the basal ganglia and the posterior limb of the internal capsule is strongly associated with the

development of a unilateral cerebral palsy (UCP).<sup>1</sup>[41,42] Restricted diffusion at the level 191 of the cerebral peduncle or above, representing pre-Wallerian degeneration of the 192 corticospinal tract (CST; visualized at best after Day 2-3), strongly predicts unfavourable 193 motor outcome (Fig. 2a).[43,44] Cerebral peduncle atrophy, reflecting established 194 degeneration of the motor tracts, can also be identified within a few weeks and is 195 prognostic of UCP (Fig. 2b).[45] Other similar network injuries (also called diaschisis), 196 remote from the infarct, are well described in the thalamus, the corpus callosum (Fig. 2c) 197 198 as well in the cerebellum. [46-49]. In addition, vessel occlusion at the level of the carotid artery or MCA is often associated with an extended stroke and unfavourable 199 200 outcome.[22,50]

Posterior circulation stroke (isolated or in association with other arterial territories) 201 represents only 10% of NAIS in large series and is associated with a better outcome, 202 203 despite frequent visual field defects [23,41] Neonatal cerebellar stroke are even rarer, 204 notably in term newborns.[51] Perforator stroke, that affects deep brain structures in 205 relation with occlusion of perforator collaterals of the main cerebral arteries, is probably underdiagnosed due to lack of symptoms and frequent occurrence in the preterm period, 206 during which it is most often detected on routine CUS. An associated concomitant cortical 207 stroke is however not rare and is associated with a worse outcome.[52] 208

209

#### 210 II.e Management

The treatment is largely supportive unless there is a treatable medical condition or complication.
A baseline routine electroencephalogram (EEG) recording is often sufficient. Interictal focal
sharp waves with preserved background activity in the healthy hemisphere are the typical

<sup>&</sup>lt;sup>1</sup> Cerebral Palsy is currently defined as a group of permanent motor disorders due to a non-progressive damage occurring early in the developing brain. Unilateral cerebral palsy represents a common subtype where only one side of the body is affected.

finding. If available, early continuous EEG-video monitoring to detect subclinical seizures and 214 215 to monitor responses treatment is advocated. [53,54] Seizures are often self-limited or controlled 216 with phenobarbital but exceptions are described. As they rarely persist beyond the neonatal 217 period, and given the potential neurotoxicity of antiepileptic drugs on the immature brain, the recommendation is now to shorten the duration of antiepileptic treatment. Most newborns can 218 be discharged without medication, although practice varies widely across centres.[4,20] Some 219 centres do even not start any antiepileptic drugs. If available, the placenta should be submitted 220 221 for pathological evaluation.[17] The recurrence risk being very low, the use of antithrombotics is not recommended unless a persistent source of embolism or a severe thrombophilia is 222 documented. 223

Similarly to adult stroke and other forms of perinatal brain injury (prematurity and HIE), 224 neuroprotective approaches have been developed. Hypothermia has been found in a single-225 226 centre study to reduce the number of seizures in HIE newborns with coexisting NAIS, and is 227 promising in preclinical models.[55] A pilot study with erythropoietin could not detect any 228 beneficial effect in a small sample. [56] At this stage, the recommended neuroprotective measure 229 is to maintain neonatal homeostasis (O<sub>2</sub>, temperature, hydration, glycaemia...), as in similar situations with neonatal distress, including acute forms of other perinatal stroke syndromes: see 230 infra. 231

232

#### 233 II.f Outcome

Beyond the neonatal period, regular surveillance all along the child development is needed to identify the occurrence of epilepsy and signs of motor and cognitive sequelae possibly amenable to intervention programs. Due to the multimodal form of impairments, a multidisciplinary approach is required and tailored to the patient's needs. Recent homogeneous cohorts have provided precious data regarding short- and medium-term outcome that are 10 important to share carefully with affected parents in the neonatal ward, where stress and anxiety
can lead to misconceptions and unrealistic projections about future.[4,11,41,57,58] These data
also serve to guide neurodevelopment surveillance and counselling. As a general rule, the larger
the stroke, the higher the risk of sequelae is.[41]

*Neonatal mortality* is around 2%, and not directly related to stroke.[11,33,41] Stroke *recurrence*after NAIS has also been shown to be around 1-2% and affects predominantly those
newborns with known risk factors, such as congenital heart disease.[16,19,59] Clinical
experience shows that NAIS does not recur in siblings.

Earlier studies reported a rate of epilepsy up to 30-50% after perinatal stroke, but these were not 247 exclusively focusing on NAIS. Recent prospective studies of term/near term NAIS 248 populations give now more consistent data, with four main findings. (i) The risk of 249 epilepsy is homogeneous, and lower than initially presumed: 9% at 2 years in the Swiss 250 251 Neuropaediatric Stroke Registry data (n=74),[11] 13% at 2.5 years in a Philadelphian 252 cohort (n=46),[60] 12% at 3.5 years in a pooled population of children from UK and the 253 Netherlands (n=151),[41] 15% at 7 years in our experience (n=80) [58] and 16.4% at 8.5 254 years in an Italian cohort (n=55).[61] Epilepsy being not necessarily permanent, the prevalence of active epilepsy in any given period is lower than the cumulative incidence 255 over time. (ii) Most children received monotherapy.[11,58,60-62] This signifies that post-256 257 NAIS epilepsy is rarely refractory. (iii) Large, bilateral and multiple strokes are predictive factors, while maintenance of antiepileptic drugs beyond the neonatal period seems 258 not.[11,41,60] (iv) Epilepsy tends to cluster with CP, poor academic performances and 259 260 cognitive impairments.[41,58]

Recent data show that the rate of CP is close to 30% with the majority of affected children being

classified GMFCS<sup>2</sup> grade I or II.[41,58] In other words, all children walk independently. Upper 262 limb is more affected. Poor hand function, seen in a minority of patients, often clusters with 263 other forms of disabilities.[58,65] Motor outcome can be predicted above all by the 264 involvement of the CST at any level. [41,52,66] This reliable prediction is explained by the 265 limited plasticity of the sensorimotor system, whose maturation is achieved early in life. Hence, 266 NAIS may trigger structural changes in both grey matter and white matter regions involved and 267 remote from the infarct site. The atrophy in the remote white matter regions, notably in 268 perilesional white matter close to the body of corpus callosum and cerebral peduncle, is related 269 to controlesional, but also ipsilesional hand function.[66,67] 270

Whatever the side and the extent of the lesion, preserved speech ability is the rule, although the 271 trajectory of early oral language milestones can be slightly delayed.[41,58,68] More subtle 272 deficits might emerge in school years where sophisticated linguistic abilities need to be 273 274 mastered.[69] Functional MRI studies have indeed shown that early injury of the language network in the dominant hemisphere can be partially compensated by a controlateral homotopic 275 276 reorganization.[70] The right-hemispheric language reorganization after unilateral left hemispheric lesion appears particularly efficient in the neonatal period.[71] Data regarding 277 written language are pending. 278

279 Three prospective studies have explored school-age *global cognitive* outcome after NAIS. Ricci

et al. observed that children had global intelligence scores in the normal range.[72] Westmacott

<sup>&</sup>lt;sup>2</sup> Motor function was classified according to the Gross Motor Function Classification System (GMFCS) 63. Palisano R, Rosenbaum P, Walter S, Russell D, Wood E, Galuppi B: **Development and reliability of a system to classify gross motor function in children with cerebral palsy**. *Dev Med Child Neurol* 1997, **39**:214-223. 64. Palisano RJ, Rosenbaum P, Bartlett D, Livingston MH: **Content validity of the expanded and revised Gross Motor Function Classification System**. Ibid.2008, **50**:744-750. The GMFCS is a validated five-level classification system to stratify CP patients according to their level of independent gross motor function on the basis of self-initiated movements with particular emphasis on sitting, walking, and wheeled mobility. The levels could be summarised as: Level I: subject walks without limitations, II: walks with limitations, III: walks using a hand-held mobility device (crutches or canes...), IV: self-mobility with limitations, may use powered mobility, and V: transported in a manual wheelchair.

et al. found in addition that NAIS preschoolers did not differ from controls, but cognitive deficits, notably in the non-verbal reasoning domain, may emerge later.[57] In the French cohort, despite preserved intellectual abilities in most children, a significant subset of children manifests low academic performance, which is well-correlated with language skills.[58]

Outcome synthesis. All in all, the studies looking at NAIS outcome show that severe 285 neurodevelopmental sequelae are rare, and that almost all children achieve independent 286 mobility, adequate communication skills and subnormal to normal intellectual abilities. Taken 287 288 altogether, approximately 60% of children exhibit mild forms of neurodevelopmental disabilities at school age, which can be easily overlooked by parents and by professionals. 289 These various forms of disabilities (cognitive impairment, behavioural disturbances, CP, 290 epilepsy...) tend to co-occur, indicating complex interconnected pathways in neurodevelopment 291 after early brain injury. This combined with environmental and psychosocial determinants 292 293 likely impact everyday aspects of the child's and family's real life.

294

# 111. Perinatal haemorrhagic stroke (PHS): neonatal haemorrhagic stroke (NHS), haemorrhagic transformation of a primary ischemic injury and presumed PHS

297 III.a Epidemiology

A recent population-based report found a term/near term birth-prevalence of primary NHS at 298 299 10.5/100,000. In the same study, the overall birth-prevalence of PHS (i.e. including haemorrhagic transformation of ischemic injury and presumed PHS) was 16/100,000.[7] This is 300 301 in line with previous data (6.2/100,000).[73] It is important to stress that these figures do not include isolated subdural or subarachnoid haemorrhage, neither germinal-matrix related 302 bleeding occurring in preterm newborns. [6] Therefore, the prevalence of PHS should be 303 304 differentiated from previous data gathering all forms of neonatal intracranial haemorrhage, 305 including asymptomatic ones.[74]

Occasionally, a defined medical condition explains the stroke: haemostasis disorders (especially 306 neonatal thrombocytopenia, with platelets count <30,000/mm<sup>3</sup>), cerebrovascular malformation, 307 trauma, and congenital heart disease/procedure.[75] Those causes are usually readily identified 308 309 but represent a minority. [7,73,74,76] Interestingly, in cryptogenic NHS, risk factors are close to those of NAIS, notably biomarkers of perpartum asphyxia, which suggest shared mechanisms 310 between both entities. Whether the duration of labour, the mode of delivery or the use of 311 assisting devices are additional independent factors, is controversial in PHS.[74,76] Many 312 313 authors agree that pre-existing materno-foetal conditions are primarily associated with PHS rather than the mode of delivery.[7,74,77,78] 314

315

#### 316 III.b Clinical manifestations and imaging

Manifestations during the neonatal period are often acute, with both focal and systemic symptoms, including seizures, unexplained apnoea, encephalopathy, feeding difficulties, fever and irritability.[7,74,76] A bulging fontanel or an excessive growth of the cranial vault is occasionally reported.

321 Due to its easy availability, CUS is often performed first and can detect significant supratentorial parenchymal lesions. It carries however some limitations for small lesions and 322 hemorrhage involving the posterior fossa or the convexities.[6,79] Despite its good sensitivity 323 324 for acute hemorrhage, the use of CT in neonatal brain imaging is not anymore recommended due to ionizing radiation. Including in the emergency setting, the preferential imaging modality 325 is MRI. It must be carried out with appropriate sequences sensitive to blood content to better 326 delineates the site of bleeding and associated ischemic areas, and will help to understand the 327 328 underlying pathology (Fig. 3).[6] Especially in the context of unexplained intraventricular 329 haemorrhage or mixed ischemic-haemorrhagic lesions, MR venography (MRV) is indicated to 330 search for sinus venous thrombosis that can mimic a primary NHS.[76]

Presumed PHS are less commonly identified that their ischemic equivalent (see section V). 331 Children might present with global developmental delay, seizures and early hand asymmetry. 332 The detection on imaging of a circumscribed old brain lesion with haemosiderin deposits can 333 lead to consider the diagnosis of presumed PHS (Fig. 4). Investigations should seek to identify a 334 predisposing condition such as hereditary haemorrhagic telangiectasia or bleeding diathesis.[4] 335 If associated features are present such as congenital cataracts, extensive white matter changes on 336 imaging or in the presence of a suggestive family history, COL4A1/2 mutations should be 337 338 searched.[80,81]

339

#### 340 III.c Management and outcome

Most often, the management is supportive and often requires a multidisciplinary approach: 341 neonatology, haematology, neurology, and neurosurgery. Haemoglobin level should be 342 343 monitored and blood products transfusion might necessary. Prompt haematological work-up is mandatory to identify a bleeding diathesis (immune thrombocytopenia, coagulopathy, 344 345 extracorporeal membrane oxygenation-related haemostatic disturbances) that will require 346 specific forms of treatment.[6,78] It is of interest to observe that PHS related to fetal/neonatal thrombocytopenia is often multicompartimental involving in particular the subarachnoid space, 347 which might raise the suspicion.[82,83] Other exceptional causes of PHS that require 348 349 specialised management include ruptured neonatal intracranial aneurysms and arteriovenous 350 malformations.[84,85]

Acute decompressive craniectomy and/or hematoma evacuation is rarely performed in PHS and is reserved for cases with massive or infratentorial haemorrhage inducing herniation, brain stem compression or acute obstructive hydrocephalus when an external ventricular drain placement might be required.[7,74,86] The indication for surgery should be particularly weighed if the haemorrhage is thought to be secondary in order to avoid damage to an underlying preserved 356 brain tissue.[87]

PHS is encumbered with significant mortality related to the extent of the initial haemorrhage. Long-term outcome for survivors is however often better than for its ischemic counterpart and more favourable than expected initially despite a dramatic presentation at onset.[74,78]. This said, outcome is worst when PHS is associated with either NAIS, HIE or a chronic deleterious condition such as haemophilia.[7,78,88] The risk of *recurrence* is low and the occurrence of *epilepsy* varies from 10 to 15%.[7,89]

363

#### 364 IV. Neonatal cerebral sinus venous thrombosis (CSVT)

#### 365 IV.a Epidemiology

Newborns represent the most affected age-group of children affected by CSVT, with a birth-366 prevalence of 1.4-12/100,000 and a male predominance.[90] This is however likely to be 367 368 underestimated due to heterogeneous non-specific manifestations, lack of clinicians' awareness, 369 and difficulties in confirming the diagnosis.[90]. Common materno-foetal determinants are 370 gestational hypertension, chorioamnionitis, foetal distress and perpartum asphyxia. Although 371 prothrombotic disorders are frequently reported, their contribution is probably minor.[90,91] Mechanical compression of the superior sagittal sinus in supine position might represent an 372 easily prevented cause through adequate positioning.[92] As for NAIS and PHS, pathogenesis 373 374 cannot be usually reduced to a single cause, but involves many of the factors mentioned above.

375

#### 376 IV.b Clinical and imaging manifestations

Most newborns with CSVT present at birth or within the first week with non-specific signs that
explains the diagnostic delay. Seizures at onset (in approximately 60-70%) will prompt
neuroimaging. CSVT as an incidental finding already occurs, either in severely ill-newborns
(e.g. in case of bacterial meningitis) or in asymptomatic newborns, notably those with extremely
16

low birthweight.[90,93] In rare cases, newborns have been discharged home and a dramatic 381 delayed presentation with seizures and encephalopathy may reflect the abrupt onset of 382 intraventricular haemorrhage. This delayed presentation can also be mild and unspecific.[93,94] 383 384 The goal of imaging is to detect a thrombus or an absent flow in the brain venous system and associated parenchymal injuries. [95] Conversely, the detection of an unexplained centrally 385 located brain ischemic or haemorrhagic lesions raises the possibility of a CSVT and imaging 386 modalities will confirm this suspicion.[91] Although CUS and CT venography may have a role, 387 388 MRV is the gold standard.[90,93] Careful imaging interpretation is however mandatory in newborns where flow gaps in the venous system are frequent. Contrast-enhanced MRV might 389 390 be required, particularly in the acute phase.[96] Multiple sinuses involvement is common and simultaneous involvement of both the superficial and the deep venous system is related to worse 391 outcome. Parenchymal (often ischemic and haemorrhagic) injury is detectable in half of 392 393 cases.[90,91,97] Intraventricular haemorrhage with a unilateral thalamic haemorrhage is a 394 typical presentation of neonatal CSVT often caused by straight sinus thrombosis (Fig. 5a,b).[94] 395

#### **396 IV.c Management**

In regard to significant long-term morbidities, and the tendency to observe thrombus 397 propagation with a higher risk of brain damage, a number of paediatric stroke centres have 398 399 addressed the necessity to plan clinical trials on the utility of anticoagulation therapy (ACT) in neonatal CSVT.[98,99] It appears indeed that low molecular-weighted heparin is safe in 400 401 newborns, even in the setting of significant haemorrhage.[99] There is however insufficient data 402 to determine if ACT is efficient and it remains indicated on a case-by-case basis.[91,98,100] A 403 pragmatic attitude is to initiate ACT if there is thrombus propagation in order to prevent 404 additional brain insults. Due to rapid sinus recanalization in infants, the duration should be 405 shorter that in older children and radiological reassessment can be done already at 6-12

406 weeks.[91,97,101]

407

#### 408 IV.d Outcome

409 The high incidence of intracranial haemorrhage and of comorbid medical conditions might partly explain the *mortality* rate, which has been reported as 2-19%.[90,102] Most surviving 410 children exhibit neurodevelopmental impairment, including epilepsy.[90,98,101,103] Adverse 411 outcome is predicted by the presence of a parenchymal infarct, bilateral involvement and 412 413 neurological comorbidities.[91,101] The subgroup of term newborns, with deep venous thrombosis and thalamic haemorrhage is at risk of developing late onset epilepsy with 414 continuous spike and wave during sleep or related spectrum, that might lead to cognitive and 415 behavioural sequelae.[94] 416

417

# V. Presumed perinatal ischemic stroke: Arterial presumed perinatal ischemic stroke (APPIS) and Periventricular venous infarction (PVI)

420 Due to similar presentation despite distinct pathophysiology, both entities are discussed421 simultaneously while emphasizing relevant differences.

422

#### 423 V.a Epidemiology and pathogenesis

424 Prevalence of APPIS is probably underestimated due to the difficulty to register all children

425 whose presentation is subtle and delayed. The Estonian Paediatric Stroke Database brought a

figure of birth-prevalence to be around 40/100,000.[8] Two-thirds are due to PVI and one-third

- to APPIS. The same ratio was found in Japan.[104]
- 428 Most of the materno-foetal risk factors already discussed with NAIS, PHS and CSVT have been
- 429 incriminated and similar conclusions have been reached regarding the multifactorial origin of
- these perinatal vascular events.[105] Antepartum conditions such as pre-eclampsia, infections

and past history of miscarriage are found more frequently in PVI than in NAIS.[106,107]
Interestingly, acute perpartum factors are found in the other way more often in APPIS vs. PVI,
raising the question that some (most?) APPIS are occurring around birth, and are possibly
missed paucisymptomatic NAIS.[107]

Otherwise, antepartum conditions are in line with the presumed pathogenesis of PVI, which correspond to the well-recognised germinal matrix haemorrhage of the preterm, yet occurring here in utero. This haemorrhage leads to compression of the medullar veins that drain the periventricular white matter causing a venous infarction. Timing of insult corresponds therefore from 24 to 34 weeks' GA.[105]

#### 440 V.b Clinical manifestations

Early hand preference and asymmetric reaching can be already detected in the first months of 441 life.[108] This usually becomes obvious after 4-6 months and is the main reason for referral, but 442 443 the diagnosis is commonly delayed for many months after the first parental concern.[67] 444 Neurological examination reveals a varied spectrum of impairment, from subtle differences in 445 hand dexterity or arm neglect to major spasticity with limited hand and finger movements. 446 Although there are in general no sensory complaints, deficit in tactile perception can be demonstrated.[109] According to the topography of the lesion, predominant upper limb 447 impairment is typical in APPIS, while PVI tends to cause predominant lower limb 448 449 spasticity.[104]

A minority of infants with APPIS present with epileptic spasms or focal seizures rather than by
motor features.[106,110] Finally, a small subset of children will present with non-specific signs
such as developmental delay.

453

#### 454 V.c Imaging

455 MRI confirms the clinical suspicion, determines the mechanism and the extent of insults and 19 456 provides important data regarding prognosis.

In APPIS, the porencephalic cyst involves cortical and subcortical grey matter in the MCA territory.[111,112] Some visible remnant fibres can be functional.[113] In case of PVI, there is periventricular tissue loss, gliosis and eventually haemosiderin deposition while cortex and basal ganglia are spared.[111] PVI can be either very subtle with little deformation of the lateral ventricle and corpus callosum tissue loss or much larger extending to the subcortical layer (Fig. 6a,b).

New MRI techniques coupled with diffusion tensor imaging, repetitive transcranial magnetic 463 stimulation and functional MRI have enabled a better understanding of the reorganization of the 464 465 motor and somatosensory cortex including related pathways, as well as the language areas after 466 a focal perinatal brain injury.[114-116] These modalities, currently restricted for research purposes, might be important in the future to predict adverse outcome and to guide early 467 468 intervention.[115,117] Numerous neuroimaging and neurophysiological data have highlighted the influence of timing, size, and location of early brain injury on the plasticity of the brain 469 470 motor system and of the hand function.[118]

471 Briefly, unilateral injury to the developing brain can lead to different patterns of reorganization.[70,119] Many patients with pre- or perinatally acquired unilateral lesions to the 472 motor cortex or the CST will develop ipsilateral cortico-spinal pathways that allow the 473 474 unaffected hemisphere to partially control the paretic hand. This type of interhemispheric 475 reorganization is often observed following unilateral periventricular lesions (as in PVI), which damage the CST in the periventricular white matter, but might also be seen following perinatal 476 477 AIS. [120] Mirror movements are a clinical argument in favour of this interhemispheric reorganization of motor function.[121,122] 478

479 In contrast, in a group of patients with unilateral perinatal MCA stroke, primary motor cortex

(M1) has been found to be represented in the ipsilesional precentral gyrus.[123] Functional MRI20

481 studies, which enable visualization of cortical motor activity, corroborate these findings and 482 show that active movements of the paretic hand activate areas in both the ipsi- and 483 controlesional hemispheres.[124] Abnormal maintenance of these ipsilateral CST, that could 484 seem, at first glance, a favourable condition, represents clinically a form of maladaptive model 485 of plasticity inducing excessive mirror movements hindering proper rehabilitation and might 486 restrict the use of constraint-induced movement therapy.[125-128]

487

#### 488 V.d Management and outcome

Being the main clinical manifestation, *UCP* is present in almost all cases.[129]. As evidencebased guidelines are lacking, there is much debate regarding the timing and the type of early intervention that can be implemented.[130-132]

492 The risk of associated *cognitive impairment* and *learning disabilities* should not be overlooked 493 when the child enters school. Children with cortical involvement, i.e. with APPIS, have a higher 494 risk.[104,111] Most of them have however normal-range intellectual abilities with perceptual 495 non-verbal reasoning often lower than verbal abilities that tend to be better preserved whatever 496 the side and the extent of the lesion. [133,134] Although there is no true cognitive decline, global impairment might appear more obvious as children are growing, due to insufficient intellectual 497 resources to master more complex skills, including sophisticated linguistic knowledge.[135-498 499 137] Active epilepsy has been repeatedly reported to impact cognitive outcome, with a 500 cumulative effect over time.[135,138]

501 Cognitive assessment should go beyond the simple assessment of intelligence by standardized

tests. Many children with UCP will present with learning disabilities, visuo-spatial deficits, and

- 503 weak executive and attention skills.[139-141] Mathematic learning disorder appears to be
- particularly prevalent among children with CP.[140] *Epilepsy*, more frequent in APPIS than in
- 505 PVI, negatively impacts the degree of recovery and optimal plasticity.[104,111,142]
  - 21

506

#### 507 VI. Conclusion and therapeutic perspectives

This overview of the various syndromes should enable the clinician to better appreciate the diversity of the lesions labelled perinatal stroke. Although useful in clinical practice, this term encompasses distinct early brain injuries, not only regarding their mechanisms but also their timing, their risk factors and, above all, their consequences for the developing brain.

Preclinical and epidemiological studies remain critical to better clarify the various predictive 512 513 and prognostic determinants and their respective contributions in the distinct entities in order to plan meaningful management, as well as preventive and neuroprotective strategies. As shown in 514 515 this review, most of the situations described cannot be reduced to a single causative link, but bring together numerous maternal, foetal and neonatal risk factors that culminate around the 516 time of birth. Despite significant progresses, these preventive and acute neuroprotective 517 518 strategies for reducing the incidence and the impact of early brain injuries (including the various perinatal stroke syndroms) in the developing brain remain at the preclinical 519 520 stage.[143,144]

521 Irrespective to the vascular type or time of perinatal stroke, infants with overt clinical signs of motor dysfunction should get early referral to a specialized child rehabilitation clinics. 522 Although no interventions appear as the gold standard, some newly therapeutic approaches 523 524 might soften the emerging motor deficit. The constraint induced movement therapy, the hand-arm bimanual intensive therapy and intensive therapy based on motor learning appear 525 promising, but their effect remain small.[145,146] Whether or not very early intervention 526 527 soon after discharge can be beneficial and alter the developmental trajectory of children with perinatal stroke at risk of CP is still unclear.[130,145,147,148] In this setting, NAIS and other 528 529 forms of perinatal stroke represent a unique opportunity not only to understand, but also to assess the effectiveness of early therapy pre-symptomatic based on the concept of 530

developmental brain plasticity. It is acknowledged that focal perinatal brain injury has 531 differential effects on the sensorimotor, language and visual system.[114] While the latter two 532 are exhibiting robust capacities of regional and controlateral reorganisation, the sensorimotor 533 534 system is however already relatively mature at birth and less prone to plasticity.[149] This explains why lesions affecting predominantly the CST are highly predictive of CP.[66] This 535 must be balanced with the fact that CST projections evolve dramatically during the 2 first years 536 of life and that ispilateral projections are normally progressively withdrawn to favour a 537 controlateral hemispheric control. These data underpin the need not only to better assess both 538 CST in perinatal stroke using clinical, radiological and neurophysiological measures, but also to 539 target it in interventional approaches.[115] As such, safety data and promising results of 540 transcranial magnetic as a tool to modulate neuroplasticity are now available in older children 541 with UCP.[150] Whether or not similar type treatment could be applied in newborns after 542 543 perinatal stroke at risk of CP, before the onset of any visible deficit is unknown.[151] Beyond 544 motor-targeted interventions, there is also a trend towards multifaceted program that promote all 545 aspects of child development in close collaboration with the family and the caregivers. Mixed 546 programs, integrating multiples approaches tailored to the child needs and regional availability will certainly continue to develop in the near future, hopefully in parallel with dedicated clinical 547 548 research.[152]

## 549 Acnowledgments, Sources of Funding and Conflicts-of-Interest/Disclosures

550 None for all authors.

#### 551 **References**

- Longo LD, Ashwal S: William Osler, Sigmund Freud and the evolution of ideas concerning cerebral palsy. J Hist Neurosci 1993, 2:255-282.
- Raju TN, Nelson KB, Ferriero D, Lynch JK, Participants N-NPSW: Ischemic perinatal stroke:
   summary of a workshop sponsored by the National Institute of Child Health and Human
   Development and the National Institute of Neurological Disorders and Stroke. *Pediatrics* 2007, 120:609-616.
- 3. Kirton A, Deveber G: Life after perinatal stroke. *Stroke* 2013, 44:3265-3271.
- 560 4. Dunbar M, Kirton A: Perinatal stroke: mechanisms, management, and outcomes of early
   561 cerebrovascular brain injury. Lancet Child Adolesc Health 2018, 2:666-676.
- 562 5. Benders MJ, Groenendaal F, De Vries LS: **Preterm arterial ischemic stroke**. *Semin Fetal* 563 *Neonatal Med* 2009, **14**:272-277.
- 564 6. Tan AP, Svrckova P, Cowan F, Chong WK, Mankad K: Intracranial hemorrhage in neonates: A
   565 review of etiologies, patterns and predicted clinical outcomes. Eur J Paediatr Neurol
   566 2018, 22:690-717.
- 7. Cole L, Dewey D, Letourneau N, Kaplan BJ, Chaput K, Gallagher C, Hodge J, Floer A, Kirton A:
   Clinical Characteristics, Risk Factors, and Outcomes Associated With Neonatal
   Hemorrhagic Stroke: A Population-Based Case-Control Study. JAMA Pediatr 2017,
   171:230-238.
- 8. Laugesaar R, Kolk A, Tomberg T, Metsvaht T, Lintrop M, Varendi H, Talvik T: Acutely and retrospectively diagnosed perinatal stroke: a population-based study. Stroke 2007, 38:2234-2240.
- 574 9. Kirkham FJ, Zafeiriou D, Howe D, Czarpran P, Harris A, Gunny R, Vollmer B: Fetal stroke and
   575 cerebrovascular disease: Advances in understanding from lenticulostriate and venous
   576 imaging, alloimmune thrombocytopaenia and monochorionic twins. Eur J Paediatr
   577 Neurol 2018, 22:989-1005.
- 578 10. Darmency-Stamboul V, Cordier AG, Chabrier S: [Neonatal arterial ischemic stroke in term or
   579 near-term newborns: prevalence and risk factors]. Arch Pediatr 2017, 24:9S3-9S11.
- 11. Grunt S, Mazenauer L, Buerki SE, Boltshauser E, Mori AC, Datta AN, Fluss J, Mercati D, Keller E,
   Maier O, et al.: Incidence and outcomes of symptomatic neonatal arterial ischemic
   stroke. Pediatrics 2015, 135:e1220-1228.
- 12. Benders MJ, Groenendaal F, Uiterwaal CS, Nikkels PG, Bruinse HW, Nievelstein RA, de Vries LS:
   Maternal and infant characteristics associated with perinatal arterial stroke in the
   preterm infant. Stroke 2007, 38:1759-1765.
- 13. Benders MJ, Groenendaal F, Uiterwaal CS, de Vries LS: Perinatal arterial stroke in the preterm
   infant. Semin Perinatol 2008, 32:344-349.
- 588 14. Giraud A, Guiraut C, Chevin M, Chabrier S, Sebire G: Role of Perinatal Inflammation in
   589 Neonatal Arterial Ischemic Stroke. Front Neurol 2017, 8:612.
- 15. Luo L, Chen D, Qu Y, Wu J, Li X, Mu D: Association between hypoxia and perinatal arterial
   ischemic stroke: a meta-analysis. *PLoS One* 2014, 9:e90106.
- 16. Martinez-Biarge M, Cheong JL, Diez-Sebastian J, Mercuri E, Dubowitz LM, Cowan FM: Risk
   Factors for Neonatal Arterial Ischemic Stroke: The Importance of the Intrapartum
   Period. J Pediatr 2016.
- 17. Bernson-Leung ME, Boyd TK, Meserve EE, Danehy AR, Kapur K, Trenor CC, 3rd, Lehman LL,
   Rivkin MJ: Placental Pathology in Neonatal Stroke: A Retrospective Case-Control Study. J
   *Pediatr* 2018, 195:39-47 e35.

- Search Straight S
- 19. Lehman LL, Beaute J, Kapur K, Danehy AR, Bernson-Leung ME, Malkin H, Rivkin MJ, Trenor CC,
  3rd: Workup for Perinatal Stroke Does Not Predict Recurrence. Stroke 2017, 48:20782083.
- 20. Debillon T, Ego A, Chabrier S: Clinical practice guidelines for neonatal arterial ischaemic
   stroke. Dev Med Child Neurol 2017, 59:980-981.
- Kirton A, Armstrong-Wells J, Chang T, Deveber G, Rivkin MJ, Hernandez M, Carpenter J, Yager
   JY, Lynch JK, Ferriero DM, et al.: Symptomatic neonatal arterial ischemic stroke: the
   International Pediatric Stroke Study. *Pediatrics* 2011, 128:e1402-1410.
- Fluss J, Garcia-Tarodo S, Granier M, Villega F, Ferey S, Husson B, Kossorotoff M, Muehlethaler
   V, Lebon S, Chabrier S: Perinatal arterial ischemic stroke related to carotid artery
   occlusion. Eur J Paediatr Neurol 2016.
- 23. van der Aa NE, Dudink J, Benders MJ, Govaert P, van Straaten HL, Porro GL, Groenendaal F, de
   Vries LS: Neonatal posterior cerebral artery stroke: clinical presentation, MRI findings,
   and outcome. Dev Med Child Neurol 2013, 55:283-290.
- 614 24. Govaert P: Neonatal brain arteriopathies. Dev Med Child Neurol 2010, 52:117-118.
- 615 25. Chabrier S, Husson B, Dinomais M, Landrieu P, Nguyen The Tich S: New insights (and new interrogations) in perinatal arterial ischemic stroke. *Thromb Res* 2011, 127:13-22.
- 617 26. Arnaez J, Garcia-Alix A: Extracerebral thrombosis in symptomatic neonatal arterial ischemic
   618 stroke. Eur J Paediatr Neurol 2017, 21:687-688.
- Elbers J, Viero S, MacGregor D, DeVeber G, Moore AM: Placental pathology in neonatal
   stroke. *Pediatrics* 2011, 127:e722-729.
- 621 28. Guiraut C, Cauchon N, Lepage M, Sebire G: Perinatal Arterial Ischemic Stroke Is Associated to
   622 Materno-Fetal Immune Activation and Intracranial Arteritis. Int J Mol Sci 2016, 17.
- 423 29. Amlie-Lefond CM, Basir MA, Franciosi RA: Fatal neonatal stroke from a prenatal cardiac
   424 thrombus. *Pediatr Neurol* 2008, 38:140-142.
- 30. Lequin MH, Peeters EA, Holscher HC, de Krijger R, Govaert P: Arterial infarction caused by
   carotid artery dissection in the neonate. Eur J Paediatr Neurol 2004, 8:155-160.
- 627 31. Katsarou AM, Galanopoulou AS, Moshe SL: Epileptogenesis in neonatal brain. Semin Fetal
   628 Neonatal Med 2018, 23:159-167.
- 32. Lehman LL, Rivkin MJ: Perinatal arterial ischemic stroke: presentation, risk factors,
   evaluation, and outcome. *Pediatr Neurol* 2014, **51**:760-768.
- 33. Chabrier S, Saliba E, Nguyen The Tich S, Charollais A, Varlet MN, Tardy B, Presles E, Renaud C,
  Allard D, Husson B, et al.: Obstetrical and neonatal characteristics vary with birthweight
  in a cohort of 100 term newborns with symptomatic arterial ischemic stroke. Eur J
  Paediatr Neurol 2010, 14:206-213.
- 635 34. Olive G, Agut T, Echeverria-Palacio CM, Arca G, Garcia-Alix A: Usefulness of Cranial
   636 Ultrasound for Detecting Neonatal Middle Cerebral Artery Stroke. Ultrasound Med Biol
   637 2019.
- 638 35. Ecury-Goossen GM, Raets MM, Lequin M, Feijen-Roon M, Govaert P, Dudink J: Risk factors,
   639 clinical presentation, and neuroimaging findings of neonatal perforator stroke. Stroke
   640 2013, 44:2115-2120.
- 36. Cowan F, Mercuri E, Groenendaal F, Bassi L, Ricci D, Rutherford M, de Vries L: Does cranial
   ultrasound imaging identify arterial cerebral infarction in term neonates? Arch Dis Child
   *Fetal Neonatal Ed* 2005, 90:F252-256.
- 37. Lee S, Mirsky DM, Beslow LA, Amlie-Lefond C, Danehy AR, Lehman L, Stence NV, Vossough A,
  Wintermark M, Rivkin MJ, et al.: Pathways for Neuroimaging of Neonatal Stroke. Pediatr *Neurol* 2017, 69:37-48.

- 647 38. Rutherford MA, Ramenghi LA, Cowan FM: Neonatal stroke. Arch Dis Child Fetal Neonatal Ed
  648 2012, 97:F377-384.
- 39. van der Aa NE, Benders MJ, Groenendaal F, de Vries LS: Neonatal stroke: a review of the
   current evidence on epidemiology, pathogenesis, diagnostics and therapeutic options.
   Acta Paediatr 2014, 103:356-364.
- 40. van der Aa NE, Benders MJ, Vincken KL, Groenendaal F, de Vries LS: The course of apparent
   diffusion coefficient values following perinatal arterial ischemic stroke. *PLoS One* 2013,
   8:e56784.
- 41. Wagenaar N, Martinez-Biarge M, van der Aa NE, van Haastert IC, Groenendaal F, Benders M,
  Cowan FM, de Vries LS: Neurodevelopment After Perinatal Arterial Ischemic Stroke. *Pediatrics* 2018, 142.
- 42. Boardman JP, Ganesan V, Rutherford MA, Saunders DE, Mercuri E, Cowan F: Magnetic
   resonance image correlates of hemiparesis after neonatal and childhood middle
   cerebral artery stroke. *Pediatrics* 2005, **115**:321-326.
- 43. Husson B, Hertz-Pannier L, Renaud C, Allard D, Presles E, Landrieu P, Chabrier S, Group AV:
   Motor outcomes after neonatal arterial ischemic stroke related to early MRI data in a
   prospective study. *Pediatrics* 2010, **126**:912-918.
- 44. Kirton A, Shroff M, Visvanathan T, deVeber G: Quantified corticospinal tract diffusion
   restriction predicts neonatal stroke outcome. *Stroke* 2007, 38:974-980.
- 45. Dudink J, Mercuri E, Al-Nakib L, Govaert P, Counsell SJ, Rutherford MA, Cowan FM: Evolution
   of unilateral perinatal arterial ischemic stroke on conventional and diffusion-weighted
   MR imaging. AJNR Am J Neuroradiol 2009, 30:998-1004.
- 46. Dudink J, Counsell SJ, Lequin MH, Govaert PP: DTI reveals network injury in perinatal stroke.
  Arch Dis Child Fetal Neonatal Ed 2012, 97:F362-364.
- 47. Okabe T, Aida N, Niwa T, Nozawa K, Shibasaki J, Osaka H: Early magnetic resonance detection
   of cortical necrosis and acute network injury associated with neonatal and infantile
   cerebral infarction. *Pediatr Radiol* 2014, 44:597-604.
- 48. Craig BT, Carlson HL, Kirton A: Thalamic diaschisis following perinatal stroke is associated
   with clinical disability. *Neuroimage Clin* 2019:101660.
- 49. Craig BT, Olsen C, Mah S, Carlson HL, Wei XC, Kirton A: Crossed Cerebellar Atrophy in
   Perinatal Stroke. Stroke 2018:STROKEAHA118022423.
- 50. Husson B, Hertz-Pannier L, Adamsbaum C, Renaud C, Presles E, Dinomais M, Kossorotoff M,
  Landrieu P, Chabrier S: MR angiography findings in infants with neonatal arterial
  ischemic stroke in the middle cerebral artery territory: A prospective study using circle
  of Willis MR angiography. Eur J Radiol 2016, 85:1329-1335.
- 51. Muhlbacher T, Bohner G, Buhrer C, Dame C: Cerebellar Infarction: Unusual Manifestation
   with Facial Palsy, Focal Seizures, and Secondary Generalization. Neonatology 2018,
   113:33-36.
- 52. Ecury-Goossen GM, van der Haer M, Smit LS, Feijen-Roon M, Lequin M, de Jonge RC, Govaert
   P, Dudink J: Neurodevelopmental outcome after neonatal perforator stroke. Dev Med
   Child Neurol 2015.
- 53. Shellhaas RA, Chang T, Tsuchida T, Scher MS, Riviello JJ, Abend NS, Nguyen S, Wusthoff CJ,
   Clancy RR: The American Clinical Neurophysiology Society's Guideline on Continuous
   Electroencephalography Monitoring in Neonates. J Clin Neurophysiol 2011, 28:611-617.
- 691 54. Nguyen The Tich S: [Place of EEG in the management of arterial ischemic stroke newborn].
   692 Arch Pediatr 2017, 24:9S41-49S45.
- 55. Harbert MJ, Tam EW, Glass HC, Bonifacio SL, Haeusslein LA, Barkovich AJ, Jeremy RJ, Rogers
   EE, Glidden DV, Ferriero DM: Hypothermia is correlated with seizure absence in
   perinatal stroke. J Child Neurol 2011, 26:1126-1130.

- 56. Benders MJ, van der Aa NE, Roks M, van Straaten HL, Isgum I, Viergever MA, Groenendaal F,
   de Vries LS, van Bel F: Feasibility and safety of erythropoietin for neuroprotection after
   perinatal arterial ischemic stroke. J Pediatr 2014, 164:481-486 e481-482.
- 57. Westmacott R, Askalan R, MacGregor D, Anderson P, Deveber G: Cognitive outcome following
   unilateral arterial ischaemic stroke in childhood: effects of age at stroke and lesion
   location. Dev Med Child Neurol 2010, 52:386-393.
- 58. Chabrier S, Peyric E, Drutel L, Deron J, Kossorotoff M, Dinomais M, Lazaro L, Lefranc J,
   Thebault G, Dray G, et al.: Multimodal Outcome at 7 Years of Age after Neonatal Arterial
   Ischemic Stroke. J Pediatr 2016, 172:156-161 e153.
- 59. Kurnik K, Kosch A, Strater R, Schobess R, Heller C, Nowak-Gottl U, Childhood Stroke Study G:
   Recurrent thromboembolism in infants and children suffering from symptomatic
   neonatal arterial stroke: a prospective follow-up study. *Stroke* 2003, 34:2887-2892.
- 60. Billinghurst LL, Beslow LA, Abend NS, Uohara M, Jastrzab L, Licht DJ, Ichord RN: Incidence and
   predictors of epilepsy after pediatric arterial ischemic stroke. *Neurology* 2017, 88:630 637.
- Suppiej A, Mastrangelo M, Mastella L, Accorsi P, Grazian L, Casara G, Peruzzi C, Carpanelli ML,
   Janes A, Traverso A, et al.: Pediatric epilepsy following neonatal seizures symptomatic of
   stroke. Brain Dev 2016, 38:27-31.
- 62. Wusthoff CJ, Kessler SK, Vossough A, Ichord R, Zelonis S, Halperin A, Gordon D, Vargas G, Licht
   DJ, Smith SE: Risk of later seizure after perinatal arterial ischemic stroke: a prospective
   cohort study. *Pediatrics* 2011, 127:e1550-1557.
- 717 63. Palisano R, Rosenbaum P, Walter S, Russell D, Wood E, Galuppi B: Development and reliability
   718 of a system to classify gross motor function in children with cerebral palsy. Dev Med
   719 Child Neurol 1997, 39:214-223.
- 64. Palisano RJ, Rosenbaum P, Bartlett D, Livingston MH: Content validity of the expanded and
   revised Gross Motor Function Classification System. Dev Med Child Neurol 2008, 50:744 750.
- 65. Sreenan C, Bhargava R, Robertson CM: Cerebral infarction in the term newborn: clinical
   presentation and long-term outcome. *J Pediatr* 2000, 137:351-355.
- 66. Dinomais M, Hertz-Pannier L, Groeschel S, Chabrier S, Delion M, Husson B, Kossorotoff M,
   Renaud C, Nguyen The Tich S, Group AVS: Long term motor function after neonatal
   stroke: Lesion localization above all. *Hum Brain Mapp* 2015, 36:4793-4807.
- 67. Dinomais M, Hertz-Pannier L, Groeschel S, Delion M, Husson B, Kossorotoff M, Renaud C,
   Chabrier S, The Tich SN, Group AVS: Does Contralesional Hand Function After Neonatal
   Stroke Only Depend on Lesion Characteristics? *Stroke* 2016, 47:1647-1650.
- 68. Trauner DA, Eshagh K, Ballantyne AO, Bates E: Early language development after peri-natal
   stroke. Brain Lang 2013, 127:399-403.
- 69. Reilly JS, Wasserman S, Appelbaum M: Later language development in narratives in children
   with perinatal stroke. *Dev Sci* 2013, 16:67-83.
- 735 70. Staudt M: Reorganization after pre- and perinatal brain lesions. J Anat 2010, 217:469-474.
- 736 71. Lidzba K, Kupper H, Kluger G, Staudt M: The time window for successful right-hemispheric
   737 language reorganization in children. Eur J Paediatr Neurol 2017, 21:715-721.
- 72. Ricci D, Mercuri E, Barnett A, Rathbone R, Cota F, Haataja L, Rutherford M, Dubowitz L, Cowan
   F: Cognitive outcome at early school age in term-born children with perinatally acquired
   middle cerebral artery territory infarction. *Stroke* 2008, **39**:403-410.
- 741 73. Armstrong-Wells J, Johnston SC, Wu YW, Sidney S, Fullerton HJ: Prevalence and predictors of
   742 perinatal hemorrhagic stroke: results from the kaiser pediatric stroke study. *Pediatrics* 743 2009, 123:823-828.

- 744 74. Brouwer AJ, Groenendaal F, Koopman C, Nievelstein RJ, Han SK, de Vries LS: Intracranial hemorrhage in full-term newborns: a hospital-based cohort study. *Neuroradiology* 2010, 52:567-576.
- 747 75. Jhawar BS, Ranger A, Steven D, Del Maestro RF: Risk factors for intracranial hemorrhage
   748 among full-term infants: a case-control study. Neurosurgery 2003, 52:581-590;
   749 discussion 588-590.
- 750 76. Bruno CJ, Beslow LA, Witmer CM, Vossough A, Jordan LC, Zelonis S, Licht DJ, Ichord RN, Smith
   751 SE: Haemorrhagic stroke in term and late preterm neonates. Arch Dis Child Fetal
   752 Neonatal Ed 2014, 99:F48-53.
- 753 77. Towner D, Castro MA, Eby-Wilkens E, Gilbert WM: Effect of mode of delivery in nulliparous
   754 women on neonatal intracranial injury. N Engl J Med 1999, 341:1709-1714.
- 755 78. Gupta SN, Kechli AM, Kanamalla US: Intracranial hemorrhage in term newborns:
   756 management and outcomes. *Pediatr Neurol* 2009, **40**:1-12.
- 757 79. van Wezel-Meijler G, Steggerda SJ, Leijser LM: Cranial ultrasonography in neonates: role and
   758 limitations. Semin Perinatol 2010, 34:28-38.
- 80. Shah S, Ellard S, Kneen R, Lim M, Osborne N, Rankin J, Stoodley N, van der Knaap M, Whitney
  A, Jardine P: Childhood presentation of COL4A1 mutations. *Dev Med Child Neurol* 2012,
  54:569-574.
- 762 81. Zagaglia S, Selch C, Nisevic JR, Mei D, Michalak Z, Hernandez-Hernandez L, Krithika S,
   763 Vezyroglou K, Varadkar SM, Pepler A, et al.: Neurologic phenotypes associated with
   764 COL4A1/2 mutations: Expanding the spectrum of disease. Neurology 2018, 91:e2078 765 e2088.
- 766 82. Govaert P, Bridger J, Wigglesworth J: Nature of the brain lesion in fetal allo-immune
   767 thrombocytopenia. Dev Med Child Neurol 1995, 37:485-495.
- 83. Becocci A, Felice-Civitillo C, Laurent M, Boehlen F, De Luca R, Fluss J: Intracranial Hemorrhage
   and Autoimmune Thrombocytopenia in a Neonate: A Rare "Unpredictable" Event. Child
   Neurol Open 2018, 5:2329048X18768693.
- 84. Mohotti JE, Carter NS, Zhang VJW, Lai LT, Xenos C, Asadi H, Chandra RV: Neonatal intracranial
   aneurysms: case report and review of the literature. J Neurosurg Pediatr 2018, 21:471 477.
- 85. Sachet M, Tardieu M, Durand P, Ozanne A, Soubrier F, Tissieres P, Chevret L, Husson B,
  Adamsbaum C, Bellesme C, et al.: [Medical care of brain malformative vascular diseases
  discovered during the pre- or neonatal period]. Arch Pediatr 2013, 20:74-81.
- 86. Blauwblomme T, Garnett M, Vergnaud E, Boddaert N, Bourgeois M, Dirocco F, Zerah M,
   Sainte-Rose C, Puget S: The management of birth-related posterior fossa hematomas in
   neonates. Neurosurgery 2013, 72:755-762; discussion 762.
- 87. Sandberg DI, Lamberti-Pasculli M, Drake JM, Humphreys RP, Rutka JT: Spontaneous
   intraparenchymal hemorrhage in full-term neonates. *Neurosurgery* 2001, 48:1042-1048;
   discussion 1048-1049.
- 88. Jhawar BS, Ranger A, Steven DA, Del Maestro RF: A follow-up study of infants with
   intracranial hemorrhage at full-term. *Can J Neurol Sci* 2005, **32**:332-339.
- 785 89. Venkatesan C, Millichap JJ, Krueger JM, Nangia S, Ritacco DG, Stack C, Nordli DR: Epilepsy
   786 Following Neonatal Seizures Secondary to Hemorrhagic Stroke in Term Neonates. J Child
   787 Neurol 2016, 31:547-552.
- 90. Berfelo FJ, Kersbergen KJ, van Ommen CH, Govaert P, van Straaten HL, Poll-The BT, van Wezel Meijler G, Vermeulen RJ, Groenendaal F, de Vries LS, et al.: Neonatal cerebral sinovenous
   thrombosis from symptom to outcome. Stroke 2010, 41:1382-1388.
- 91. Yang JY, Chan AK, Callen DJ, Paes BA: Neonatal cerebral sinovenous thrombosis: sifting the
   evidence for a diagnostic plan and treatment strategy. *Pediatrics* 2010, 126:e693-700.

- 793 92. Tan M, Deveber G, Shroff M, Moharir M, Pontigon AM, Widjaja E, Kirton A: Sagittal sinus
   794 compression is associated with neonatal cerebral sinovenous thrombosis. *Pediatrics* 795 2011, 128:e429-435.
- 93. Nwosu ME, Williams LS, Edwards-Brown M, Eckert GJ, Golomb MR: Neonatal sinovenous
   thrombosis: presentation and association with imaging. *Pediatr Neurol* 2008, 39:155 161.
- 94. Merlini L, Hanquinet S, Fluss J: Thalamic Hemorrhagic Stroke in the Term Newborn: A Specific
   Neonatal Syndrome With Non-uniform Outcome. J Child Neurol 2017, 32:746-753.
- 801 95. Ramenghi LA, Govaert P, Fumagalli M, Bassi L, Mosca F: Neonatal cerebral sinovenous
   802 thrombosis. Semin Fetal Neonatal Med 2009, 14:278-283.
- 803 96. Bracken J, Barnacle A, Ditchfield M: Potential pitfalls in imaging of paediatric cerebral
   804 sinovenous thrombosis. *Pediatr Radiol* 2013, 43:219-231.
- 805 97. Kersbergen KJ, Groenendaal F, Benders MJ, de Vries LS: Neonatal cerebral sinovenous
   806 thrombosis: neuroimaging and long-term follow-up. J Child Neurol 2011, 26:1111-1120.
- 807 98. Jordan LC, Rafay MF, Smith SE, Askalan R, Zamel KM, deVeber G, Ashwal S, International
   808 Pediatric Stroke Study G: Antithrombotic treatment in neonatal cerebral sinovenous
   809 thrombosis: results of the International Pediatric Stroke Study. J Pediatr 2010, 156:704 810 710, 710 e701-710 e702.
- 99. Moharir MD, Shroff M, Stephens D, Pontigon AM, Chan A, MacGregor D, Mikulis D, Adams M,
   deVeber G: Anticoagulants in pediatric cerebral sinovenous thrombosis: a safety and
   outcome study. Ann Neurol 2010, 67:590-599.
- 814 100. Rossor T, Arichi T, Bhate S, Hart AR, Raman Singh R: Anticoagulation in the management of
   815 neonatal cerebral sinovenous thrombosis: a systematic review and meta-analysis. Dev
   816 Med Child Neurol 2018.
- 817 101. Moharir MD, Shroff M, Pontigon AM, Askalan R, Yau I, Macgregor D, Deveber GA: A
   818 prospective outcome study of neonatal cerebral sinovenous thrombosis. J Child Neurol
   819 2011, 26:1137-1144.
- Fitzgerald KC, Williams LS, Garg BP, Carvalho KS, Golomb MR: Cerebral sinovenous
   thrombosis in the neonate. Arch Neurol 2006, 63:405-409.
- 822 103. Grunt S, Wingeier K, Wehrli E, Boltshauser E, Capone A, Fluss J, Gubser-Mercati D, Jeannet
   823 PY, Keller E, Marcoz JP, et al.: Cerebral sinus venous thrombosis in Swiss children. Dev
   824 Med Child Neurol 2010, 52:1145-1150.
- 825 104. Kitai Y, Haginoya K, Hirai S, Ohmura K, Ogura K, Inui T, Endo W, Okubo Y, Anzai M, Takezawa
   826 Y, et al.: Outcome of hemiplegic cerebral palsy born at term depends on its etiology.
   827 Brain Dev 2015.
- 828 105. Kirton A, deVeber G: Advances in perinatal ischemic stroke. *Pediatr Neurol* 2009, 40:205829 214.
- Kirton A, Shroff M, Pontigon AM, deVeber G: Risk factors and presentations of
   periventricular venous infarction vs arterial presumed perinatal ischemic stroke. Arch
   Neurol 2010, 67:842-848.
- 107. Ilves P, Laugesaar R, Loorits D, Kolk A, Tomberg T, Loo S, Talvik I, Kahre T, Talvik T: Presumed
   Perinatal Stroke: Risk Factors, Clinical and Radiological Findings. J Child Neurol 2016,
   31:621-628.
- 108. Chen CY, Tafone S, Lo W, Heathcock JC: Perinatal stroke causes abnormal trajectory and
   laterality in reaching during early infancy. *Res Dev Disabil* 2015, **38**:301-308.
- 838 109. Gordon AM, Bleyenheuft Y, Steenbergen B: Pathophysiology of impaired hand function in
   839 children with unilateral cerebral palsy. *Dev Med Child Neurol* 2013, 55 Suppl 4:32-37.
- Wu YW, March WM, Croen LA, Grether JK, Escobar GJ, Newman TB: Perinatal stroke in
   children with motor impairment: a population-based study. *Pediatrics* 2004, 114:612 619.

- 843 111. Kirton A, Deveber G, Pontigon AM, Macgregor D, Shroff M: Presumed perinatal ischemic
   844 stroke: vascular classification predicts outcomes. Ann Neurol 2008, 63:436-443.
- 845 112. Golomb MR, MacGregor DL, Domi T, Armstrong DC, McCrindle BW, Mayank S, deVeber GA:
   846 Presumed pre- or perinatal arterial ischemic stroke: risk factors and outcomes. Ann
   847 Neurol 2001, 50:163-168.
- 848 113. Staudt M: Imaging cerebral palsy. Handb Clin Neurol 2013, 111:177-181.
- 849 114. Fiori S, Guzzetta A: Plasticity following early-life brain injury: Insights from quantitative
   850 MRI. Semin Perinatol 2015, 39:141-146.
- 115. Jaspers E, Byblow WD, Feys H, Wenderoth N: The Corticospinal Tract: A Biomarker to
   Categorize Upper Limb Functional Potential in Unilateral Cerebral Palsy. Front Pediatr
   2015, 3:112.
- Liegeois F, Connelly A, Cross JH, Boyd SG, Gadian DG, Vargha-Khadem F, Baldeweg T:
   Language reorganization in children with early-onset lesions of the left hemisphere: an
   fMRI study. Brain 2004, 127:1229-1236.
- 857 117. Arnfield E, Guzzetta A, Boyd R: Relationship between brain structure on magnetic
   858 resonance imaging and motor outcomes in children with cerebral palsy: a systematic
   859 review. Res Dev Disabil 2013, 34:2234-2250.
- 118. Krageloh-Mann I: Imaging of early brain injury and cortical plasticity. *Exp Neurol* 2004, 190
   Suppl 1:S84-90.
- Holmstrom L, Vollmer B, Tedroff K, Islam M, Persson JK, Kits A, Forssberg H, Eliasson AC:
   Hand function in relation to brain lesions and corticomotor-projection pattern in
   children with unilateral cerebral palsy. Dev Med Child Neurol 2010, 52:145-152.
- 120. van der Aa NE, Verhage CH, Groenendaal F, Vermeulen RJ, de Bode S, van Nieuwenhuizen O,
   de Vries LS: Neonatal neuroimaging predicts recruitment of contralesional corticospinal
   tracts following perinatal brain injury. Dev Med Child Neurol 2013, 55:707-712.
- Staudt M, Grodd W, Gerloff C, Erb M, Stitz J, Krageloh-Mann I: Two types of ipsilateral reorganization in congenital hemiparesis: a TMS and fMRI study. Brain 2002, 125:2222-2237.
- 122. Klingels K, Jaspers E, Staudt M, Guzzetta A, Mailleux L, Ortibus E, Feys H: Do mirror
   movements relate to hand function and timing of the brain lesion in children with
   unilateral cerebral palsy? Dev Med Child Neurol 2016, 58:735-742.
- 123. Staudt M, Gerloff C, Grodd W, Holthausen H, Niemann G, Krageloh-Mann I: Reorganization
   in congenital hemiparesis acquired at different gestational ages. Ann Neurol 2004,
   56:854-863.
- 124. Van de Winckel A, Klingels K, Bruyninckx F, Wenderoth N, Peeters R, Sunaert S, Van Hecke W,
  De Cock P, Eyssen M, De Weerdt W, et al.: How does brain activation differ in children
  with unilateral cerebral palsy compared to typically developing children, during active
  and passive movements, and tactile stimulation? An fMRI study. *Res Dev Disabil* 2013,
  34:183-197.
- 125. Staudt M, Berweck S: Is constraint-induced movement therapy harmful in unilateral spastic
   cerebral palsy with ipsilateral cortico-spinal projections? *Dev Med Child Neurol* 2014,
   56:202-203.
- Kirton A: Modeling developmental plasticity after perinatal stroke: defining central
   therapeutic targets in cerebral palsy. *Pediatr Neurol* 2013, 48:81-94.
- 127. Islam M, Nordstrand L, Holmstrom L, Kits A, Forssberg H, Eliasson AC: Is outcome of
   constraint-induced movement therapy in unilateral cerebral palsy dependent on
   corticomotor projection pattern and brain lesion characteristics? Dev Med Child Neurol
   2014, 56:252-258.
- 891 128. Staudt M: Should mirror movements modify therapeutic strategies for unilateral spastic
   892 cerebral palsy? Dev Med Child Neurol 2017, 59:114-115.

- Nordstrand L, Eliasson AC, Holmefur M: Longitudinal development of hand function in
   children with unilateral spastic cerebral palsy aged 18 months to 12 years. Dev Med
   Child Neurol 2016.
- Ward R, Reynolds JE, Bear N, Elliott C, Valentine J: What is the evidence for managing tone
   in young children with, or at risk of developing, cerebral palsy: a systematic review.
   Disabil Rehabil 2016:1-12.
- 899 131. Novak I: Evidence-based diagnosis, health care, and rehabilitation for children with
   900 cerebral palsy. J Child Neurol 2014, 29:1141-1156.
- 901 132. Novak I, McIntyre S, Morgan C, Campbell L, Dark L, Morton N, Stumbles E, Wilson SA,
   902 Goldsmith S: A systematic review of interventions for children with cerebral palsy: state
   903 of the evidence. Dev Med Child Neurol 2013, 55:885-910.
- 904 133. Gonzalez-Monge S, Boudia B, Ritz A, Abbas-Chorfa F, Rabilloud M, Iwaz J, Berard C: A 7-year
   905 longitudinal follow-up of intellectual development in children with congenital
   906 hemiplegia. Dev Med Child Neurol 2009, 51:959-967.
- 907 134. Goodman R, Yude C: IQ and its predictors in childhood hemiplegia. Dev Med Child Neurol
  908 1996, 38:881-890.
- 909 135. Ballantyne AO, Spilkin AM, Hesselink J, Trauner DA: Plasticity in the developing brain:
   910 intellectual, language and academic functions in children with ischaemic perinatal
   911 stroke. Brain 2008, 131:2975-2985.
- 912 136. Ballantyne AO, Spilkin AM, Trauner DA: Language outcome after perinatal stroke: does side
   913 matter? Child Neuropsychol 2007, 13:494-509.
- 914 137. Anderson V, Spencer-Smith M, Wood A: Do children really recover better?
   915 Neurobehavioural plasticity after early brain insult. Brain 2011, 134:2197-2221.
- 916 138. Vargha-Khadem F, Isaacs E, van der Werf S, Robb S, Wilson J: Development of intelligence
   917 and memory in children with hemiplegic cerebral palsy. The deleterious consequences
   918 of early seizures. Brain 1992, 115 Pt 1:315-329.
- 139. Lidzba K, Staudt M, Wilke M, Krageloh-Mann I: Visuospatial deficits in patients with early
   left-hemispheric lesions and functional reorganization of language: consequence of
   lesion or reorganization? *Neuropsychologia* 2006, **44**:1088-1094.
- Frampton I, Yude C, Goodman R: The prevalence and correlates of specific learning
   difficulties in a representative sample of children with hemiplegia. Br J Educ Psychol
   1998, 68 (Pt 1):39-51.
- 925 141. Murias K, Brooks B, Kirton A, Iaria G: A review of cognitive outcomes in children following
   926 perinatal stroke. Dev Neuropsychol 2014, 39:131-157.
- 927 142. Fitzgerald KC, Williams LS, Garg BP, Golomb MR: Epilepsy in children with delayed
   928 presentation of perinatal stroke. J Child Neurol 2007, 22:1274-1280.
- 929 143. Baud O, Auvin S, Saliba E, Biran V: [Therapeutic management of neonatal arterial cerebral 930 infarction and neuroprotection perspectives]. Arch Pediatr 2017, 24:9546-49550.
- 144. Hagberg H, David Edwards A, Groenendaal F: Perinatal brain damage: The term infant.
   *Neurobiol Dis* 2016, 92:102-112.
- 145. Morgan C, Darrah J, Gordon AM, Harbourne R, Spittle A, Johnson R, Fetters L: Effectiveness
   of motor interventions in infants with cerebral palsy: a systematic review. Dev Med
   Child Neurol 2016.
- 936 146. Gordon AM: To constrain or not to constrain, and other stories of intensive upper
   937 extremity training for children with unilateral cerebral palsy. Dev Med Child Neurol 2011,
   938 53 Suppl 4:56-61.
- 147. Hadders-Algra M, Boxum AG, Hielkema T, Hamer EG: Effect of early intervention in infants
   at very high risk of cerebral palsy: a systematic review. Dev Med Child Neurol 2017,
   59:246-258.

- 942 148. Herskind A, Greisen G, Nielsen JB: Early identification and intervention in cerebral palsy.
   943 Dev Med Child Neurol 2015, 57:29-36.
- 944 149. Dubois J, Hertz-Pannier L, Cachia A, Mangin JF, Le Bihan D, Dehaene-Lambertz G: Structural
   945 asymmetries in the infant language and sensori-motor networks. *Cereb Cortex* 2009,
   946 19:414-423.
- 947 150. Kirton A: Advancing non-invasive neuromodulation clinical trials in children: Lessons from
   948 perinatal stroke. Eur J Paediatr Neurol 2016.
- 949 151. Kirton A: Can noninvasive brain stimulation measure and modulate developmental
   950 plasticity to improve function in stroke-induced cerebral palsy? Semin Pediatr Neurol
   951 2013, 20:116-126.
- 152. Hadders-Algra M: Early diagnosis and early intervention in cerebral palsy. Front Neurol
   2014, 5:185.

969 Figure 1 970 971 The various perinatal stroke syndromes according to timing and vascular mechanisms. 972 Haemorrhagic transformation of primary ischaemic lesion is not showed. W: weeks. 973 Figure 2 974 975 Diffusion Weight MRI of a 4-day-old neonate with hypotonia and right focal seizures. The 976 977 images are consistent with a left superficial left median cerebral artery infarct. a) Network 978 injury is visible at level of the pulvinar and the splenium of the corpus callosum (white 979 arrows); b) Restricted diffusion is present on the left cerebral peduncle suggesting early wallerian degeneration (small arrow). 980 981 Figure 3 982 983 984 Term neonate with focal seizures and lethargy. a) On this coronal T2-weighted image, a large area of low signal intensity (dark) in the right frontal cortex is identified 985 corresponding to a subpial hematoma. The underlying brain tissue is compressed and has 986 987 mixed low and high signal intensity corresponding to a swollen brain parenchyma with haemorrhagic content. b) Susceptibility weighted imaging of the same neonate confirming 988 large area of brain haemorrhage in the right frontal region. Despite extensive work-up, no 989

990 underlying cause was found.

991	Figure 4	
991	Figure 4	

993	Mild gross motor delay with axial hypotonia in a 5-month-old infant. a) MRI shows a right
994	temporal porencephaly (coronal T2-weighted image). b) On specific sequences (SWI; axial
995	view) with susceptibility to blood content, blood products deposits on the wall of the cavity
996	are well demonstrated.
997	
998	
999	Figure 5
1000	
1001	Five-day-old term neonate who presented abruptly with lethargy and opisthotonus. A large
1002	thalamic haemorrhagic stroke is seen on this axial T2-weighted image with contiguous
1003	intraventricular haemorrhage. On contrast-enhanced MR venography, large filling defects
1004	corresponding to extended thrombi are seen (double-arrow) along the superior sagittal
1005	sinus and the straight sinus.
1006	
1007	Figure 6
1008	
1009	Coronal T2-weighted images of two children who presented with delayed onset. a) A large
1010	porencephalic cavity in the left sylvian territory is seen in this 5-month-old boy who was seen
1011	first in the emergency department with infantile spasms. Simultaneously, the parents were
1012	reported diminished reaching and grasping of the right hand. (b) This child was referred due to
1013	left hand preference at the age of 7 months. Left periventricular white matter loss is well visible.

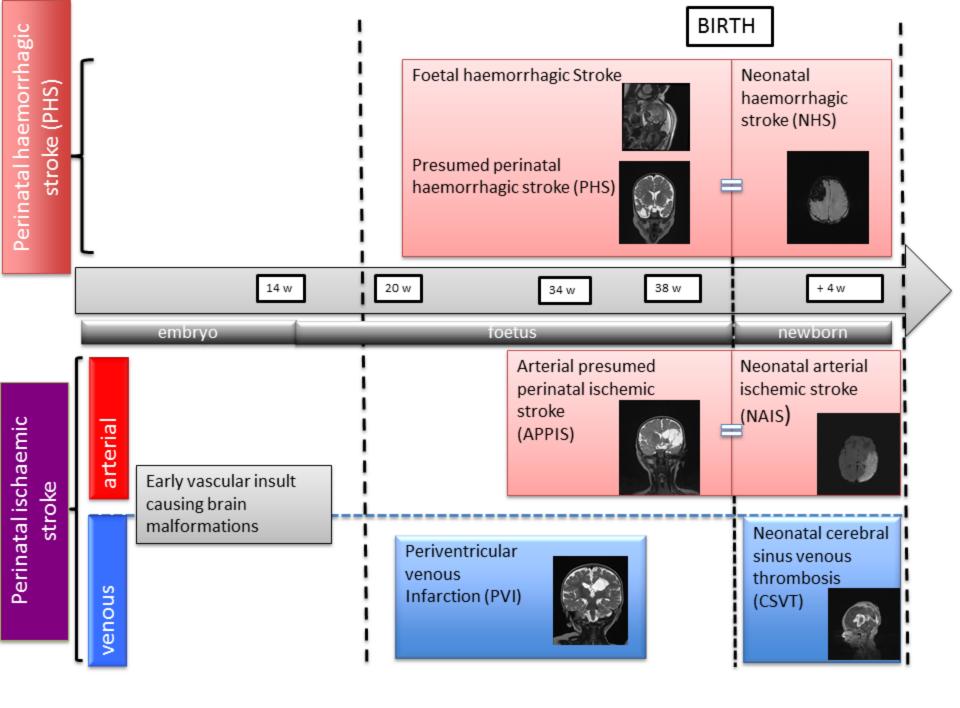

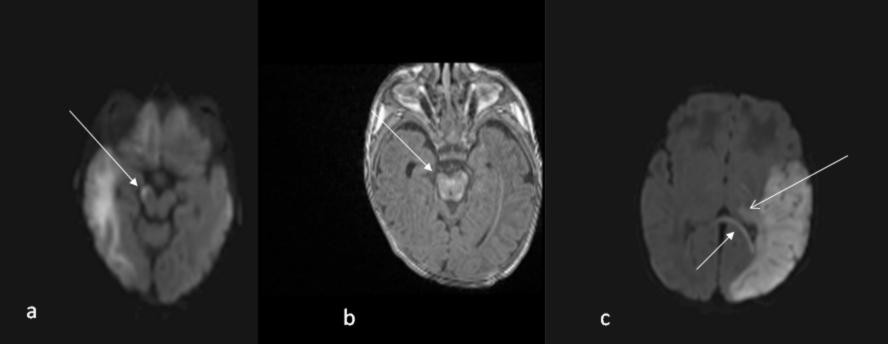

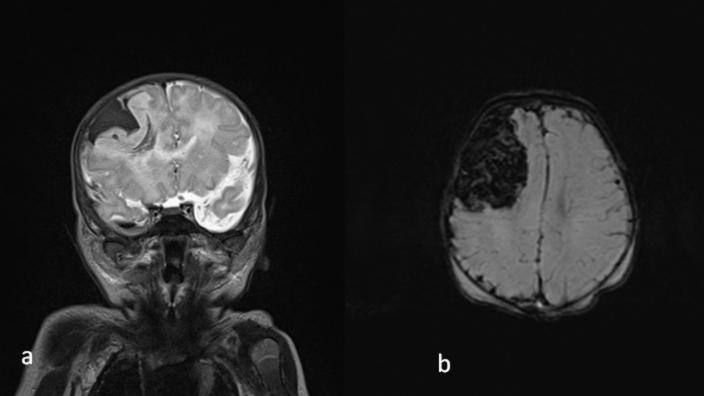

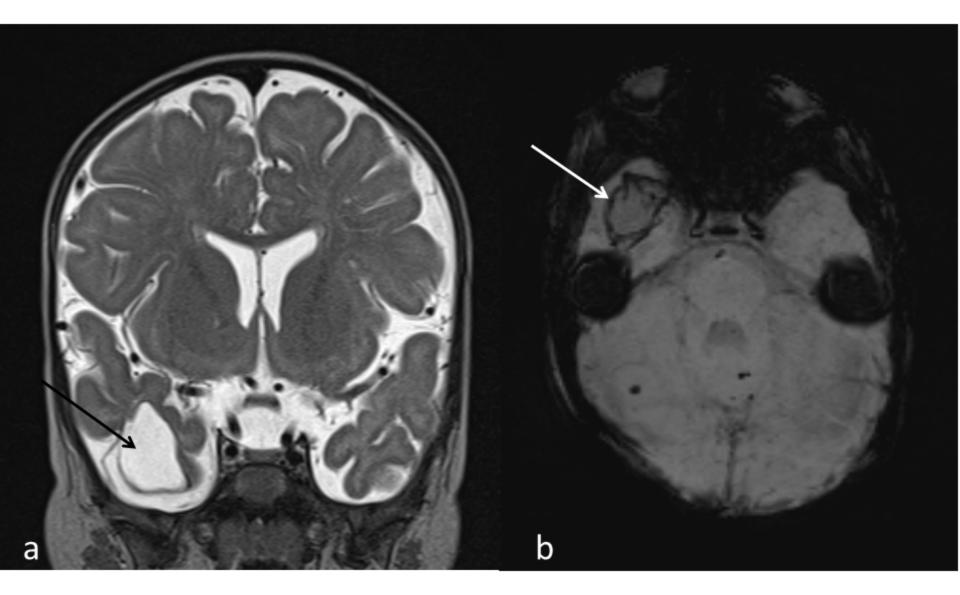

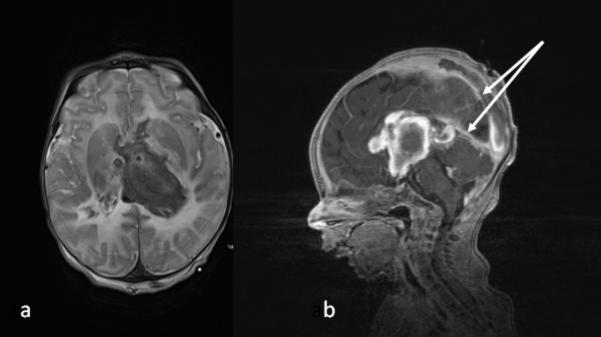

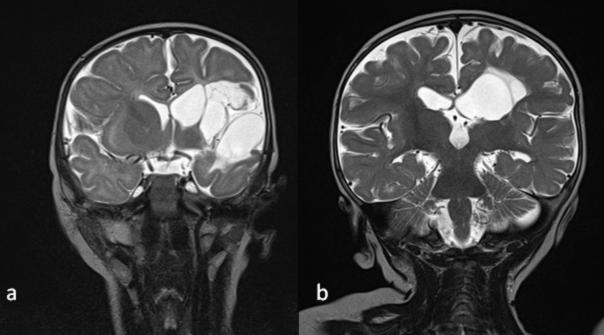

### Table

Type of stroke	<b>Birth-prevalence</b> (37-67/100,000)	Causes and risk factors (often plural)	Mechanism	Main clinical findings	Outcome
Neonatal arterial ischemic stroke (NAIS)	- 6-17/100,000 in newborns ≥35 GA (670/100,000 ≤34 GA with specific findings: see text)	Symptomatic cases - Bacterial meningitides - Cardiac disease/procedure - ECMO Cryptogenic cases - Chorioamnionitis - Perpartum asphyxia - Male sex and nulliparity	Cryptogenic cases - Placental cerebral embolism - Focal arteriopathy including cerebral vasculitis and (rarely) trauma	<ul> <li>Repeated focal seizures</li> <li>In an otherwise healthy term/near term newborn</li> </ul>	<ul> <li>- CP: 1/3 (depending on the extend and localization of the infarct site)</li> <li>- Epilepsy: 15%</li> <li>- Learning/behavioural difficulties: ++</li> <li>- Recurrence: exceptional</li> </ul>
Presumed perinatal ischemic stroke (APPIS + PVI)	- 20-29/100,000	APPIS - similar to NAIS PVI - Preeclampsia, foetal hypotrophy	APPIS - Probably similar to NAIS PVI - In utero (≤34 GA) germinal matrix haemorrhage leading to compression of the medullary veins and focal venous infarction of the periventricular white matter	<b>Delayed presentation</b> (by definition) - Most often through motor deficiency - Rarely with seizures, learning difficulties or systematic imaging	<ul> <li>- CP: quasi systematic due to the mode of presentation</li> <li>- Epilepsy and learning/behavioural difficulties: higher than NAIS for APPIS and lower for PVI</li> <li>- Recurrence: exceptional</li> </ul>
Perinatal haemorrhagic stroke (PHS; restricted by definition to term/near term newborns)	- 16/100,000	Symptomatic (rare) cases - Bleeding diathesis (thrombocytopenia) - Vascular malformation - Cardiac disease/procedure Cryptogenic cases - Perpartum asphyxia - Small for GA	<ul> <li>Primary bleeding in symptomatic cases</li> <li>Haemorrhagic transformation of an ischemic injury (due to stroke or HIE)</li> <li>In case of uni- or bilateral thalamic haemorrhage, suspect straight sinus thrombosis (see infra)</li> </ul>	Acute presentation Similar to NAIS (seizures ++) and eventually more severe in case of intracranial hypertension Delayed presentation Similar to PPIS	<ul> <li>Acute stage More severe than NAIS (mortality risk up to 25 %)</li> <li>Long term Depending on the extend and localization of the lesion and comorbid conditions (worse in symptomatic cases)</li> <li>Recurrence: exceptional</li> </ul>

Neonatal cerebral	- 1.4-12/100,000	Symptomatic cases	Virschow's triad	Acute presentation	- Long term
sinus venous		- Severe neonatal condition:		Similar to NAIS (seizures	Depending on the
thrombosis		meningitis, dehydration,		++)	association or with
(CSVT)		HIE		Discovered incidentally	parenchymal injury and
		Cryptogenic cases		in case of a severe	comorbid conditions
		- Gestational hypertension		disorder (e.g. meningitis)	- Epilepsy with continuous
		- Chorioamnionitis		or as an incidental finding	spike and wave during sleep
		- Perpartum asphyxia		in case of systematic	- Recurrence: exceptional
				imaging survey (preterm,	
				small for GA)	

GA: gestational age; ECMO: extracorporeal membrane oxygenation; HIE: hypoxic ischemic encephalopathy; CP: cerebral palsy.